The Skull



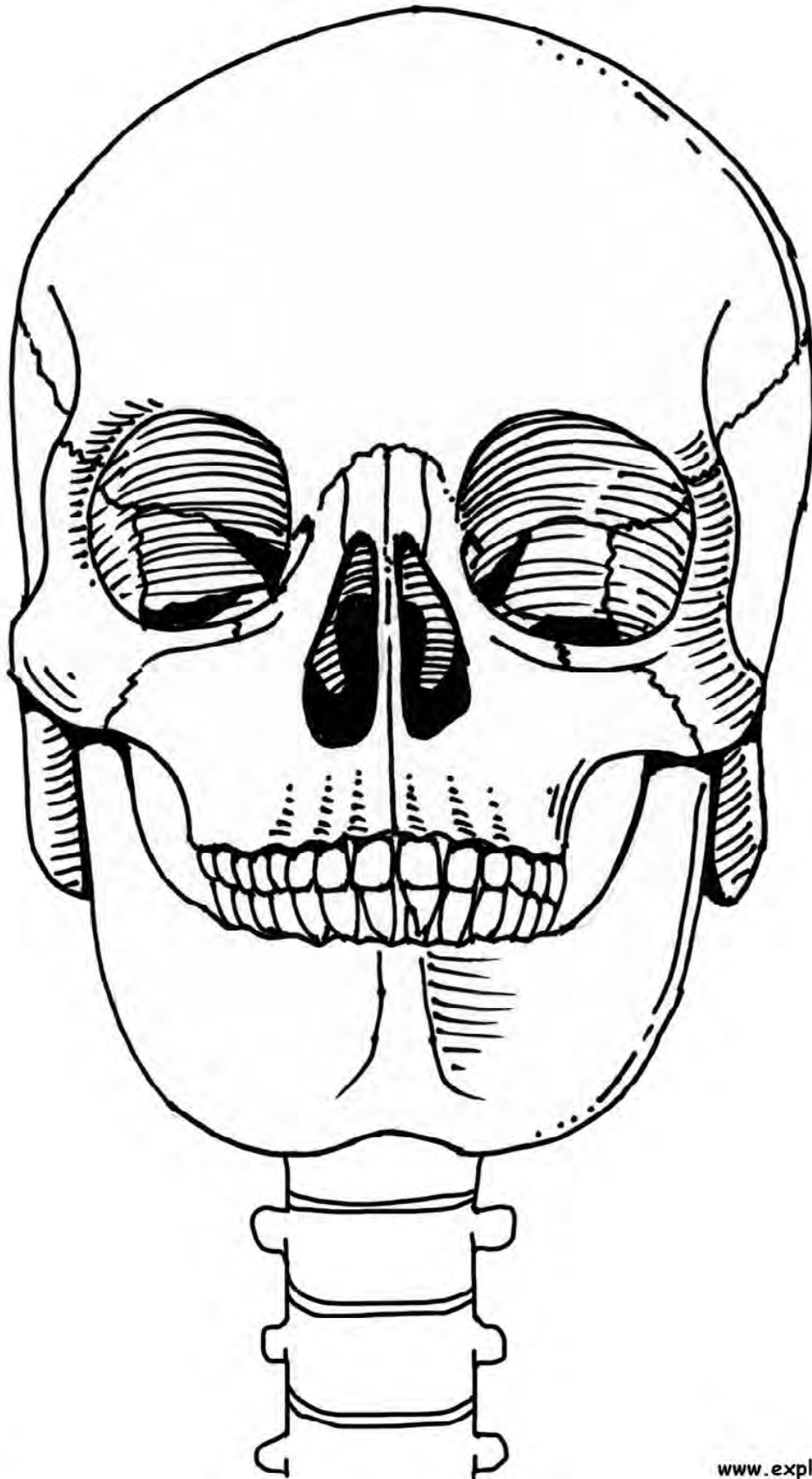

Arm Bones:
Humerus, Radius
and Ulna



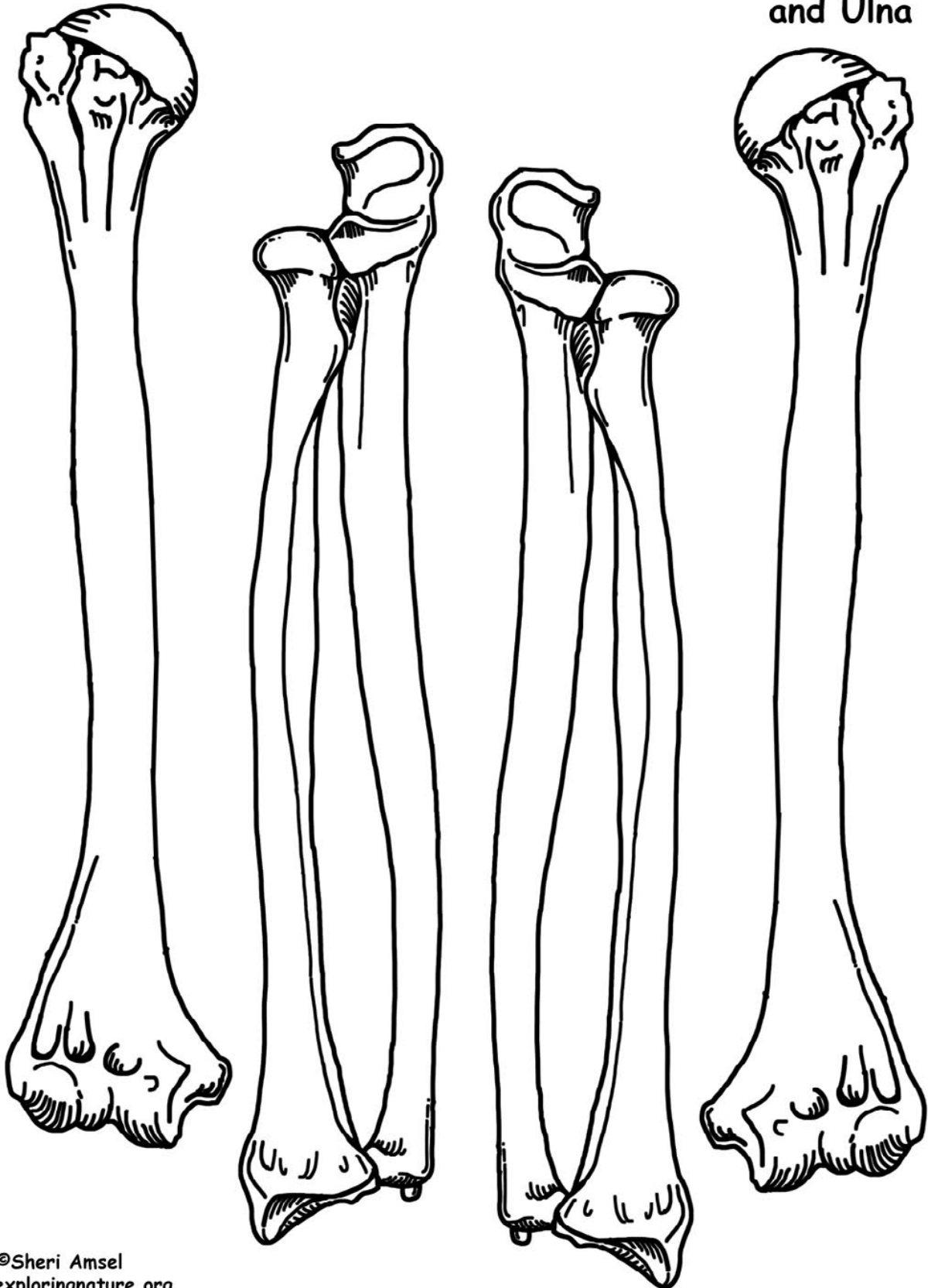

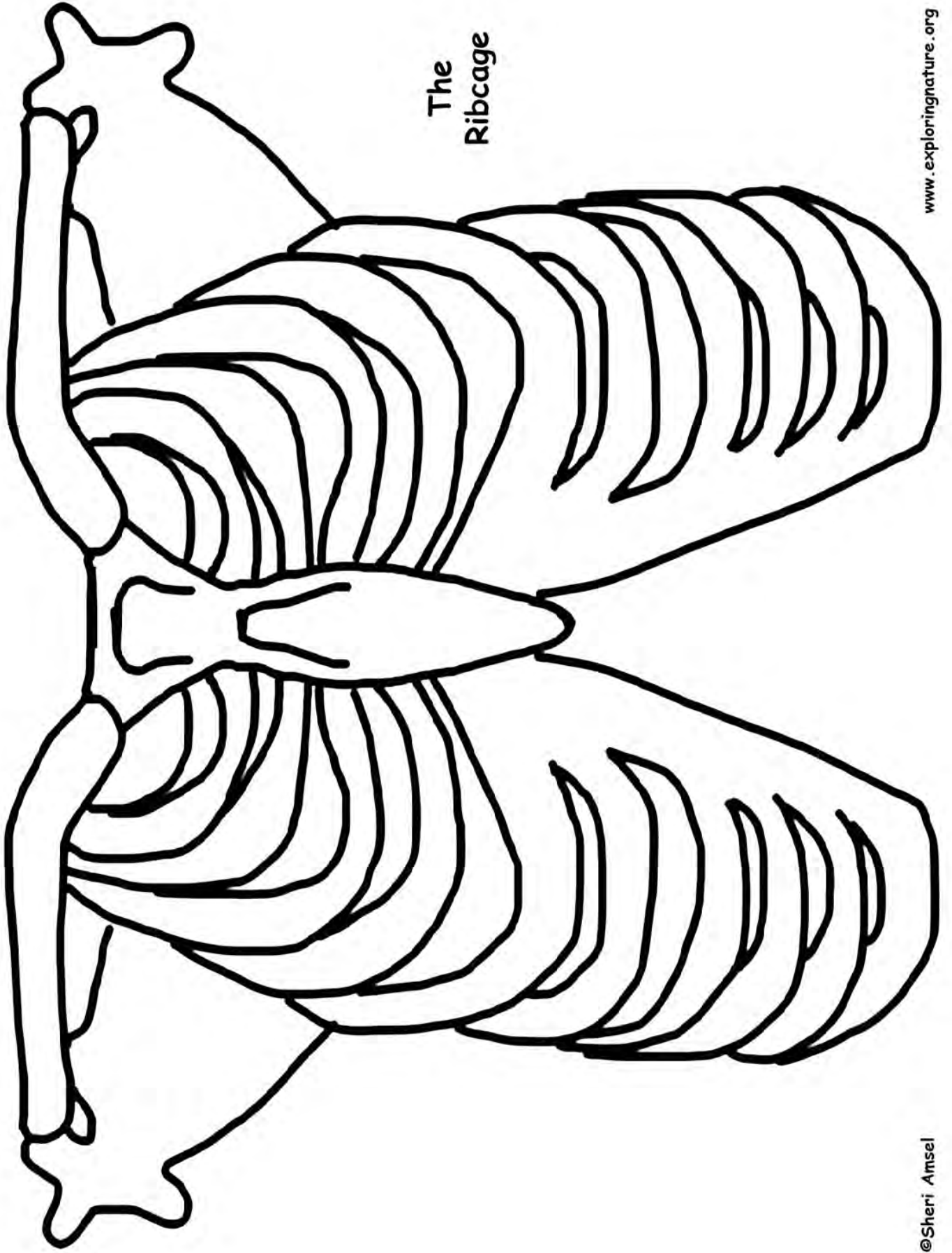

The Ribcage

The Pelvis



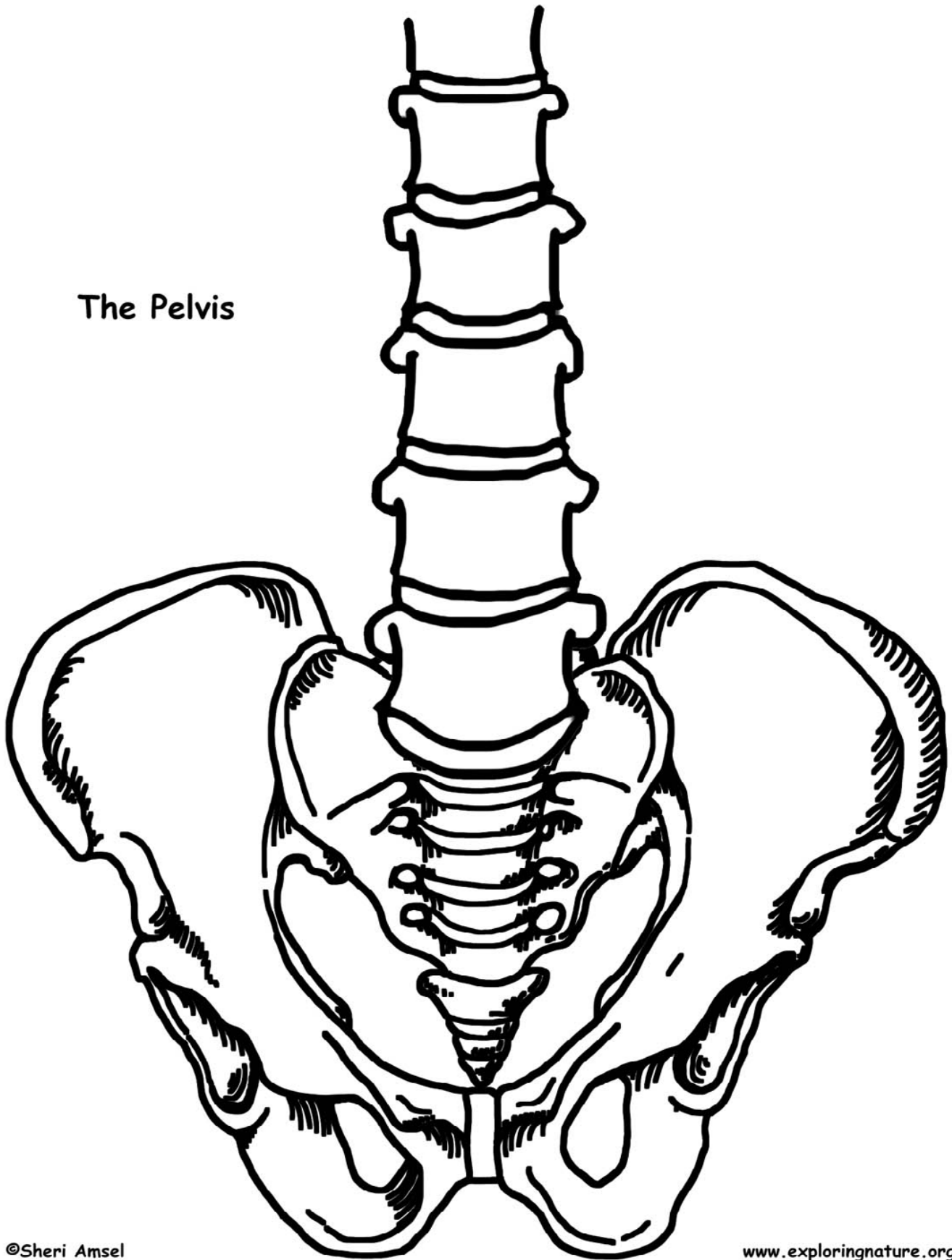

Leg Bones:
Femur, Tibia and Fibula



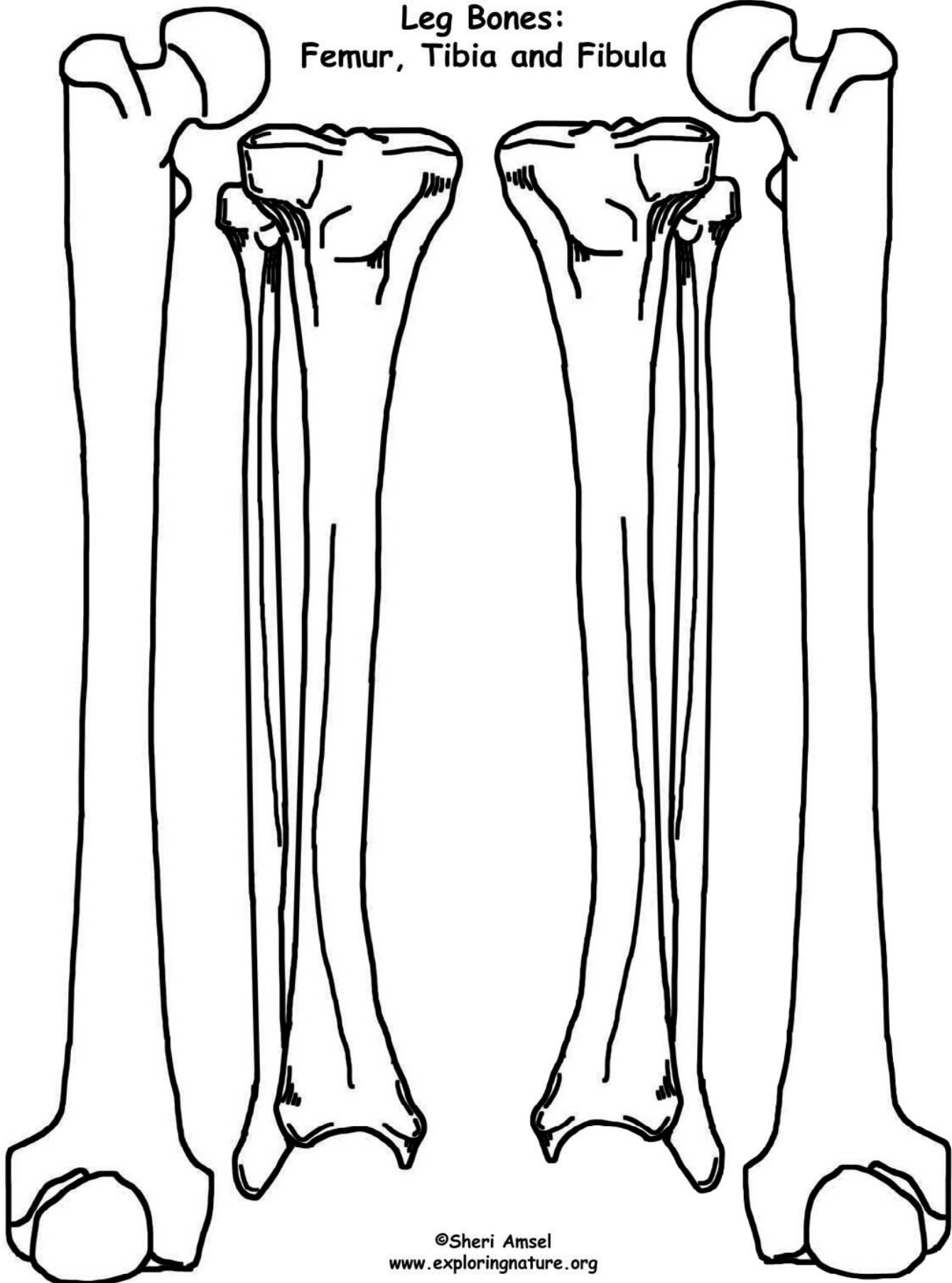

The Hands and Feet

